HENSLER SURGICAL P R O D U C T S™



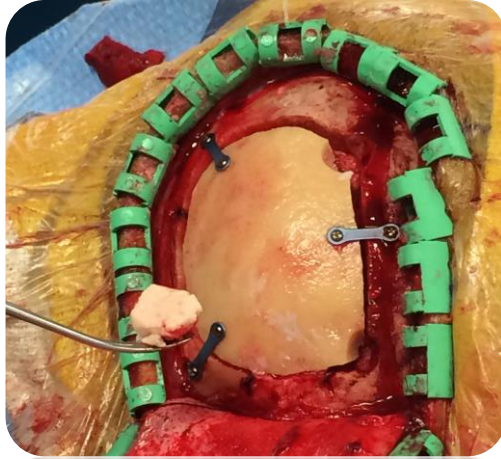

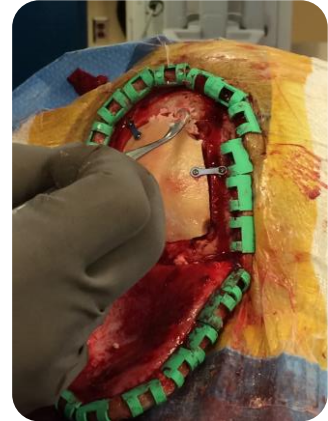

Left Temporal Craniotomy

- 10 cc harvested from Crani flap turn.
- 'Spackled' Bone into saw kerfs.
- Affords for fusion, non a fibrous union.

